

Bangladesh Journal of Pharmacology

Research Article

Hepatoprotective activity of aqueous methanolic extract of *Morus nigra* against paracetamol-induced hepatotoxicity in mice

A Journal of the Bangladesh Filannacoogical Society (BDF 3)
Journal homepage: www.banglajol.info
Abstracted/indexed in Academic Search Complete, Agroforestry Abstracts, Asia Journals Online, Bangladesh Journals Online, Biological Abstracts,
BIOSIS Previews, CAB Abstracts, Current Abstracts, Directory of Open Access Journals, EMBASE/Excerpta Medica, Global Health, Google Scholar,
HINARI (WHO), International Pharmaceutical Abstracts, Open J-gate, Science Citation Index Expanded, SCOPUS and Social Sciences Citation Index

TEST. 1001-0088

Hepatoprotective activity of aqueous methanolic extract of *Morus* nigra against paracetamol-induced hepatotoxicity in mice

Tauqeer Hussain Mallhi¹, M. Imran Qadir¹, Yusra Habib Khan² and Muhammad Ali³

¹College of Pharmacy, GC University, Faisalabad, Pakistan; ²School of Pharmaceutical Sciences, University Sains Malaysia, Penang Pulau, Malaysia; ³Institute of Molecular Biology and Biotechnology, Bahauddin Zakariya University, Multan, Pakistan.

Article Info

Received: 8 January 2014 Accepted: 13 January 2014 Available Online: 7 February 2014

DOI: 10.3329/bjp.v9i1.17337

Cite this article:

Mallhi TH, Qadir MI, Khan YH, Ali M. Hepatoprotective activity of aqueous methanolic extract of Morus nigra against paracetamol-induced hepatotoxicity in mice. Bangladesh J Pharmacol. 2014; 9: 60-66.

Abstract

Morus nigra (Family Moraceae) is traditionally used injaundice, diabetes, hypertension, cough, fever and cancer. The current study was conducted to determine hepatoprotective activity of aqueous methanolic extract of leaves of M. nigra. Two doses of 250 and 500 mg/kg p.o showed that extract of M. nigra produced significant (p<0.001) reduction in liver enzymes (ALT, AST, ALP) and total bilirubin induced by paracetamol and the results are comparable to silvmarin (p<0.001). Results were supported by histopathological investigations, phytochemical screening and detection of active constituents by HPLC. The current study showed that aqueous methanolic extract of M. nigra possess hepatoprotective activity that might be due to quercetin, luteolin and isorhamnetin. It was concluded from this study that M. nigra has hepatoprotective activity against paracetamol induced liver injury in mice.

Introduction

The problem of resistance and tolerance to the existing drugs has created a decreased efficacy of these drugs in use. This problem has been tried to be overcome by increasing the drug delivery to the target site by the use of polymers (Khalid et al., 2009; Hussain et al., 2011) or through nanotechnology (Naz et al., 2012; Ehsan et al., 2012), synthesis of new drugs, either by the use of proteomics (Qadir, 2011), or synthesis from lactic acid bacteria (Masood et al., 2011), or marine microorganisms (Javed et al., 2011). However, now-a-days, the trend is also being changed to the use of herbal products or extracts to control the diseases. The plant kingdom still holds many species containing substances of medicinal value which have yet to be discovered: large numbers of plants are constantly being screened for their possible pharmacological value particularly for their anti-inflammatory (Qadir, 2009), hypotensive (Qadir, 2010), hypoglycemic, amoebicidal, anti-fertility, cytotoxic, antibiotic (Amin et al., 2012), spasmolytic, bronchodilator (Janbaz et al., 2013), antioxidant (Janbaz et al., 2012) and hepatoprotective properties (Ahmad et al., 2012). Many plants have been identified as hepatoprotective like Trianthema decandra (Balamurugan and Muthusamy, 2008), Cocculus hirsutus (Thakare et al., 2009), Carica papaya (Sadeque and Begum, 2010), Carissa spinarum (Hegde and Joshi, 2010), Convolvulus arvensis (Ali et al., 2013), Dodonaea viscosa (Khan et al., 2013), Trichodesma sedgwickianum (Saboo et al., 2013), Ipomoea staphylina (Bag and Mumtaz, 2013) and Khamira Gaozaban Ambri Jadwar Ood Saleeb Wala (Akhtar et al., 2013).

Morus nigra (Moraceae) widely distributed in Asia, Africa, Europe, and America. It is commonly as Black Mulberry (English) and Shah-toot (Hindi/Urdu). Pharmacologically it has been reported that M. nigra is antioxidant (Ozgenet al., 2009), anti-nociceptive (Padilhaet al., 2009), anti-inflammatory (Padilhaet al., 2010), antidiabetic (Husseinzadehet al., 1999), antibacterial (Mazimbaet al., 2011), cardiac depressant (Malik et al., 2012), effective for maternal health (Volpetoet al., 2011), vermifuge and anti-cancer (Kumar and Chauhan, 2008).



Important phytoconstituents e.g. flavonoids, alkaloids and phenols have been reported in this plant (Malik et al., 2012; Özgen et al., 2009). Most of the flavonoids have hepatoprotective activity (Ali et al., 2013). Traditionally *M. nigra* is worthwhile to cure jaundice (Abbasiet al., 2009). Phytochemical profile and traditional use of *M. Nigra* in liver injury appealed us to scientifically evaluate its hepatoprotective potential.

Materials and Methods

Selection and collection of plant: The plant was selected on the basis of its traditional and phytochemical profile and collected from Allied hospital, Agriculture University, Local Nursery Farms from Faisalabad and identified by Dr. Mansoor Hameed, Associate Professor, Department of Botany, University of Agriculture Faisalabad. For future reference plant was kept in the department herbarium.

Preparation of plant extract: The leaves of the plant were washed and put to dry under shade which were finally grounded to powder (3.2 kg) with the help of commercial grinder. Powdered leaves were soaked in 8 L aqueous methanol (70:30) for 7-10 days with occasional shaking. Solution was filtered through muslin cloth and marc was pressed to achieve all filtrate. The filtrate was evaporated with the help of rotary evaporator at 70°C. At the end of evaporation dark brownish jelly like paste was obtained that was stored in amber colored glass bottle for further analysis.

Experimental animals: Swiss albino mice of both sexes weighing 22-35 g were used for study and all were kept in animal house of College of Pharmacy, GC University Faisalabad, Pakistan. The animals were housed in cages and maintained under standard laboratory conditions (temperature $25 \pm 2^{\circ}$ C) with dark and light cycle (12/12) hours). The acclimatization period was lasted for 10 days (Iwalokunet al., 2006). These were fed with standardized pellet diet and water ad libitum. All the experimental methods and materials were reviewed and approved by supervisory committee of College of Pharmacy, GC University Faisalabad. Research was con -ducted in accordance with the internationally accepted principles for laboratory animal use and cares as found in for example the European Community guidelines (EEC Directive of 1986; 86/609/EEC) or the US guidelines.

Experimental protocol: All the animals were divided into five groups having 5 animals each. Group I was control, receiving distilled water only, for seven days. Group II served as paracetamol control, receiving paracetamol p.o. 250 mg/kg dissolved in water for 7 days. Group III, silymarin control in which silymarin was given as reference drug 50 mg/kg daily for 7 days and paracetamol was administered 3 hours after silymarin (Girishet al., 2009). Group IV Received aqueous methanolic

(70:30) extract of *M. nigra* (AMMN) at doses 250 mg/kg p.o. for 7 days and received paracetamol 250 mg/kg 3 hours after extract dose. Group V received aqueous methanolic extract of *M. nigra* (AMMN) at doses 500 mg/kg p.o. for 7 days and received paracetamol 250 mg/kg 3 hours after extract dose (Sabir and Rocha, 2008). Experimental protocol was reviewed by Supervisory and Ethical committee for animal research of College of Pharmacy of Institute.

All the animals were fasted for 12 hours and anesthetized with light chloroform and sacrificed by cervical decapitation on 8th day at same time of last day dose. Blood samples were collected in eppendorf tubes for serum preparation. Hepatotoxicity was indicated by a significant elevation in the activity of ALT, AST, ALP and total bilirubin (TBR) in acetaminophen-challenged mice compared with the controls throughout the experiment (Vimal and Devaki, 2004).

Biochemical investigation: After collection of blood, clotted blood was subjected to centrifugation for separation of serum at the rate of 4,000 for 20 min. Liver function tests e.g. ALT, AST, ALP and total bilirubin was evaluated by adopting standard operating procedures (Shanmugasundaram and Venkataraman, 2006).

Histopathological studies: The liver from animals was separated and placed in 10% buffered formalin (4% formaldehyde in phosphate buffer solution). The dyes used for histopathological examination was Hematoxylin and Eosin for nuclei and cytoplasm staining into blue/purple and pink respectively. Summary of methodology is shown in Figure 1.

Phytochemical screening: The preliminary phytochemical screening of various active compounds were accomplished by methods used by Farhanet al., 2012 where filtered ethanolic extract (70%) and powdered plant were used as shown in Table I.

The results of phytochemical screening have been shown in Table II. Qualitative determination of flavornoid contents were determined by HPLC analysis of aqueous methanolic extract used in this study.

HPLC analysis for determination of phytoconstituents: For qualitative separation of compounds, SYKAM HPLC system was used equipped with S-1122 Solvent Delivery System, S-3210 UV/VIS Detector, S-5111 Injector Valve Bracket, pump (1500 series), Column oven and pre-packed C-18 column (250 × 4.5 mm, 5 um particle size). For sample injection glass syringe of 25 µL was used. Data was analyzed by using SampleClarity Light software installed in Laboratory computer attached with HP inkjet printer. HPLC protocol for determination of Flavonoids was followed according to Saddiqeet al., (2011) in which standard solutions were prepared in HPLC grade methanol at concentration 100 μg/mL and were stored in refrigerator at -20°C. All standard solutions were filtered by using 0.45 µm filters and further dilutions were made by adding methanol if needed. For

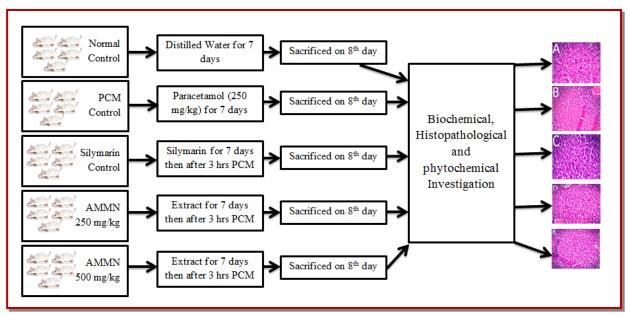

Figure 1: Summary of study methodology

Table I					
Protocols for phytochemical screening of Morus nigra					
Detection	Procedure	Observation			
Tannins	Ferric chloride reagent (FeCl3) 1% drops were added to 10 ml of the extract	Appearance blue color			
Resins	20 mL HCl 4% were added in 10 mL of extract	Turbidity			
Coumarins	5 mL of extract in a test tube was covered by a filter paper saturated in NaOH and was putted in water bath, boiled for 10 min. The filter paper was taken and exposed to UV light	Appearance green bright yellow color			
Saponins	Extract in test tube was shacked for 5 min using a vortex	Appearance of big foamy			
Alkaloids	0.2 g powder of the plant was dissolved in 10 mL of HCl 1% and they were transferred to a water bath for few min. 1 mL of the filtrated extract was treated with 2-4 drops of Dragendorff's reagent	Orange reddish precipitation			
Phenols	In beakers, 5 mL of each extract was taken and 1 mL of FeCl $_3$ 1% and 1 mL of K $_3$ (Fe(CN) $_6$) 1% were added	Fresh radish blue color			
Terpe- noids	1 mL of acetic anhydride and 2 mL of concentrated sulphuric acid were added to beakers containing 1 mL of extract	Reddish brown on the interface			
Volatile oils	$10\mathrm{mL}$ of extract was filtered by filter paper till saturation and then exposed for UV light	Appearance of a bright pinkish color			
Flavonoids	Two solutions A and B from plant extract were prepared. The solution A contains 5 mL of ethanolic extract. The solution B consists of 5 mL of ethanolic solvent added to 5 mL of KOH 50%. Then the two solutions A and B were mixed together	Appearance of yellow color			

concentration 100 μ g/mL, 0.001 g extract was weighed on sensitive weight machine and dissolved in 10 mL of methanol (HPLC grade). All the prepared samples were stored in refrigerator at 4°C and filtered through 0.45 μ m filters before HPLC analysis. Acetonitrile and water of HPLC grades were used to prepare mobile phase in 1:1 proportion. Final solution of mobile phase was acidi-fied with 1%acetic acid by adding few drops. Mobile phase was filtered through 0.45 μ m filters before use. Mobile phase was run at flow rate 1 mL/min and com-

pounds were detected at 254 nm. HPLC system was thoroughly washed with methanol before use for about one hour. After analysis retention times was compared to that of standards for detection of flavonoid contents in aqueous methanolic extract (Saddiqe et al., 2011).

Statistical analysis: All the data were subjected to oneway ANOVA (Analysis of variance) by SPSS version 17.0 (SPSS Inc., Chicago, IL, USA) for statistical analysis. Results were represented as mean ± SE.

Table II							
Effect of aqueous methanolic extract of Morus nigra (AMMN) on liver enzymes and total bilirubin							
Treatment Groups	ALT (IU/L)	AST (IU/L)	ALP (IU/L)	TBR(g/dL)			
Normal (D/W)	32.8 ± 2.1	36.5 ± 3.6	216.2 ± 10.0	0.9 ± 0.0			
Paracetamol Control (250 mg/kg)	112.1 ± 4.2	101.2 ± 9.2	413.4 ± 21.7	2.0 ± 0.2			
Silymarin (50 mg/kg) + Paracetamol	41.6 ± 3.1 ^b	39.8 ± 07.8 ^b	266.4 ± 32.7 a	0.9 ± 0.1^{a}			
AMMN (250 mg/kg) + Paracetamol	50.6 ± 7.2^{b}	41.8 ± 5.0 ^b	288.0 ± 10.1^{a}	0.9 ± 0.1^{a}			
AMMN (500 mg/kg) + Paracetamol	45.4 ± 5.0^{b}	$40.6 \pm 6.4^{\rm b}$	272.1 ± 11.2 ^b	0.9 ± 0.1^{a}			
^a p<0.01, ^b p<0.001							

Table III				
Phytochemical Screening of leaves of Morus nigra				
Active compounds	Leaves of Morus nigra			
Phenols	++			
Flavonoids	++			
Saponins	+			
Alkaloids	+			
Resins	-			
Tannins	-			
Coumarines	-			
Volatile Oils	-			
Terpinoids	-			
(+++) high amount after added of reagent immediately; (++) moderate amount after 5 min of reagent added; (+) low amount after 10 min of reagent added and (-) absent of active compound after 20 min				

Results

The normal ALT value $32.8 \pm 2.1 \text{ IU/L}$ elevated to 112.1± 4.2 IU/L by paracetamol intoxication. After administration of 250 and 500 mg/kg of aqueous methanolic extract of M. nigrathe mean ALT values were observed as $50.6 \pm 7.2 \text{ IU/L}$ (p<0.001) and $45.4 \pm 5.0 \text{ IU/L}$ (p<0.001) respectively which was comparable to silymarin control $41.6 \pm 3.1 \text{ IU/L}$ (p<0.001). The normal mean value of AST 36.5 \pm 3.6 IU/L was elevated to $101.2 \pm 9.2 \text{ IU/L}$ with paracetamol ingestion which was reduced to $41.8 \pm 5.0 \text{ IU/L}$ (p<0.001) and $40.6 \pm 6.4 \text{ IU/L}$ (p<0.001) with doses of 250 and 500 mg/kg of aqueous methanolic extract respectively. AST reduction is also comparable to that of silymarin control 39.8 \pm 7.8 IU/L (p<0.001). The normal mean value of ALP 216.2 \pm 10.0 IU/L increased by administration of paracetamol to $413.4 \pm 21.8 \text{ IU/L}$. Agueous methanolic extract 250 and 500 mg/kg brought the enzyme value of ALP to the $288.0 \pm 10.1 \text{ IU/L}$ (p<0.01) and $272.1 \pm 11.2 \text{ IU/L}$ (p<0.001) respectively which was comparable to the standard silymarin 266.4 ± 32.7 IU/L (p<0.01). Normal mean value of total bilirubin (TBR) in mice was raised from 0.9 ± 0.03 to 2.1 ± 0.2 g/dL by paracetamol administration. When these animals were treated with 250 and 500 mg/kg of aqueous methanolic extract the total bilirubin reduced to 0.2 ± 0.1 g/dL (p<0.01) and 0.9 ± 0.1 g/dL (p<0.01) respectively which were comparable to that of silymarin control $0.9 \pm 0.1 \text{ g/dL}$ (p<0.01). There were no significant differences in effects between two doses of the extract, except ALP values as shown in Table II.

Histopathological examination of liver sections also supports biochemical investigation as shown in Figure 2. (A) Normal liver cells (B) PCM ingestion cause inflamed and necrotic cells with marked sinusoidal constriction (C) and recovery of cells with silymarin (D, E). Recovery of cells were observed with both doses of extracts. Effects of aqueous methanolic extract can be compared with silymarin as both showing improvement in hepatocytes necrosis, inflammation, portal vein and sinusoidal constriction and ballooning. Necrotic, ballooned and inflamed are shown in Figure 2. These results demonstrate aqueous methanolic extract provides protection if pretreatment was administered to mice before paracetamol injection and significant hepatitis can be seen in livers where pretreatments of extract were not provided.

Phytochemical screening of leaves of *M. nigra* revealed the presence of important phytoconsitutents as shown in Table III. Flavonoids are important compounds in plants and have previously reported to have hepatoprotective activity. In our study moderate amount of flavonoids was present in leaves of the plant. Qualitative determination of these flavonoids was conducted by HPLC analysis.

The results of HPLC chromatogram can be compared with standard retentions times according to Saddiquet al., 2011. Aqueous methanolic extract of *M. nigra* showed presence of luteolin (1.96 min), quercetin (2.05 min) and isorhamnetin (2.74 min) as shown in the Figure 3.

Discussion

M. nigra is popular and widely distributed specie of Moraceae family. In this study hepatoprotective activity of leaves of *M. nigra* was evaluated by using mice as experimental animals. Aqueous methanolic extract of *M. nigra*with 250 mg/kg reduces elevated ALT by 55% (p<0.001), AST by 59% (p<0.001), ALP by 30% (p<0.01) and TBR by 54% (p<0.01) as compared to paracetamol control. At 500 mg/kg dose, elevated ALT reduced by 60% (p<0.001), AST by 60% (p<0.001), ALP by 34%

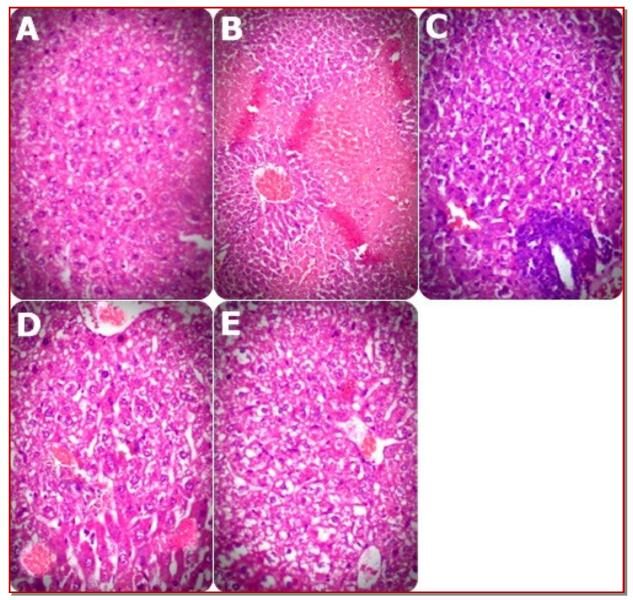

Figure 2: Histopathological pictures of (A) Normal hepatocytes (B) Paracetamol treated group, marked inflammation, necrosis, sinusoidal constrictions and ballooning (C) Silymarin treated group, improvement in necrosis, inflammation, ballooning and moderate dilatation of sinusoids (D) Extract 250 mg/kg treated group, mild inflammation ballooning and moderate sinusoidal dilatation (E) Extract 500 mg/kg treated group, moderated inflammation, mild ballooning, mild necrosis and moderate sinusoidal dilatation

(p<0.001) and TBR by 54% (p<0.01) as compared to paracetamol control. There is insignificant (p>0.05) difference between two doses with exception of ALP whose reduction is higher with 500 mg/kg (p<0.001) as compared to 250 mg/kg (p<0.01). These results are also comparable to that of silymarin (p<0.001, as compared to paracetamol control). Hepatoprotective potential of *M. nigra* might be due to presence of flavonoids, phenols and saponins; the phytoconstituents determined by phytochemical screening. It has been documented that flavonoids have very important contribution for hepatoprotective action. Therefore, qualitative investiga

-tion of flavonoids was conducted through isocratic flow HPLC. The results of this qualitative investigation revealed the presence of luteolin, quercetin and isorham -netin in aqueous methanolic extract of *M. nigra*. Luteolin (Domitrovićet al., 2009), isorhamnetin (Kim et al., 2012) and quercetin (Janbazet al., 2004), all are famous for its anti-oxidant and hepatoprotective potential. Due to its edible nature, easy accessibility and economical factor, *M. nigra* can be a good source of active continents having tolerable potential for liver health.

This plant also contains alkaloids as shown in phytochemistry of plant in our study. The alkaloids may be

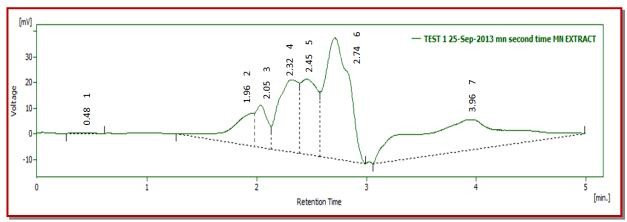

Figure 3: HPLC Chromatogram of aqueous methanolic extract of *Morus nigra*showing presence of quercetin, luteolin and isorhamnetin

hepatotoxic at higher doses (Ali et al., 2013), so there is need to determine its dose for hepatoprotective action. The possible mechanism of action may be due to free radical scavenger and antioxidant activities of identified compound (An et al., 2005; Oh et al., 2004).

Conclusion

Previous traditional hepatoprotective use, HPLC analysis and animal testing provide evidence that *M. nigra* has hepatoprotective activity against paracetamolinduced liver injury in mice.

Financial Support

Self-funded

Conflict of Interest

Authors declare no conflict of interest

Acknowledgements

Authors are thankful to Qaisar Mahmood and Asif Masud for their contribution to accomplish this study.

References

Abbasi AM, Khan MA, Ahmad M, Zafar M, Khan H, Muhammad N, Sultana S. Medicinal plants used for the treatment of jaundice and hepatitis based on socio-economic documentation. Afr J Biotechnol. 2009; 8: 1643-50.

Ahmad M, Mahmood Q, Gulzar K, Akhtar MS, Saleem M, Qadir MI. Antihyperlipidaemic and hepatoprotective activity of *Dodonaea viscosa* leaves extracts in alloxan-induced diabetic rabbits (*Oryctolagus cuniculus*). Paki Vet J. 2012; 32: 50-54.

Akhtar MS, Asjad HMM, Bashir S, Malik A, Khalid R, Gulzar F, Irshad N. Evaluation of anti-oxidant and hepatoprotective effects of Khamira Gaozaban Ambri Jadwar Ood Saleeb Wala (KGA). Bangladesh J Pharmacol. 2013; 8: 44-48.

Ali M, Qadir MI, Saleem M, Janbaz KH, Gul H, Hussain L, Ahmed B. Hepatoprotective potential of *Convolvulus arvensis* against paracetamol-induced hepatotoxicity. Bangladesh J Pharmacol. 2013; 8: 300-04.

Amin N, Qadir MI, Khan TJ, Abbas G, Ahmad B, Janbaz KH, Ali M. Antibacterial activity of Vacuum liquid chromategraphy (VLC) isolated fractions of chloroform extracts of seeds of Achyranthes aspera. J Chem Soc Pak. 2012; 34: 589-92.

An RB, Kim HC, Tian YH, Kim YC. Free radical scavenging and hepatoprotective constituents from the leaves of Juglanssinensis. Arch Pharmacal Res. 2005; 28: 529-33.

Bag AK, Mumtaz SMF. Hepatoprotective and nephroprotective activity of hydroalcoholic extract of *Ipomoea staphylina* leaves. Bangladesh J Pharmacol. 2013; 8: 263-68.

Balamurugan G, Muthusamy P. Observation of the Hepatoprotective and anti-oxidant activities of *Trianthema decandra* Linn. (Vallaisharunnai) roots on carbon tetrachloridetreated rats. Bangladesh J Pharmacol. 2008; 3: 83-89.

Domitrović R, Jakovac H, Milin Č, Radošević-Stašić B. Doseand time-dependent effects of luteolin on carbon tetrachloride-induced hepatotoxicity in mice. Exp Toxicol Pathol. 2009; 61: 581-89.

Ehsan O, Qadir MI, Malik SA, Abbassi WS, Ahmad B. Efficacy of nanogold-insulin as a hypoglycemic agent. J Chem Soc Pak. 2012; 34: 365-70.

Fakhree MAA, Nazemiyeh H. Are anthocyanins and flavonoids responsible for the blood pressure lowering effect and antiplatelet activity of *Morus nigra*? Biomed Int. 2012; 2: 97-98.

Farhan H, Rammal H, Hijazi A, Badran B. Preliminary phytochemical screening and extraction of polyphenol from stems and leaves of a Lebanese plant *Malva parviflora* L. Int J Curr Pharm Res. 2012; 4: 55-59.

Girish C, Koner BC, Jayanthi S, Ramachandra Rao K, Rajesh B, Pradhan SC. Hepatoprotective activity of picroliv, curcumin and ellagic acid compared to silymarin on paracetamol induced liver toxicity in mice. Fundam Clin Pharmacol. 2009; 23: 735-45.

Hegde K, Joshi AB. Hepatoprotective and antioxidant effect of *Carissa spinarum* root extract against CCl₄ and paracetamol induced hepatic damage in rats. Bangladesh J Pharmacol. 2010; 5: 73-76.

Hosseinzadeh H, Sadeghi A. Antihyperglycemic effects of *Morus nigra* and *Morus alba* in mice. Pharm Pharmacol Lett. 1999; 9: 63-65.

- Hussain A, Khalid SH, Qadir MI, Massud A, Ali M, Khan IU, Saleem M, Iqbal MS, Asghar S, Gul H. Water uptake and drug release behaviour of methyl methacrylate-co-itaconic acid [P(MMA/IA)] hydrogels cross-linked with methylene bis-acrylamide. J Drug Deliv Sci Tech. 2011; 21: 249-55.
- Iwalokun BA, Efedede BU, Alabi-Sofunde JA, Oduala T, Magbagbeola OA, Akinwande AI.. Hepatoprotective and anti-oxidant activities of *Vernonia amygdalina* on acetaminophen-induced hepatic damage in mice. J Med Food. 2006; 9: 524-30.
- Jain A, Soni M, Deb L, Jain A, Rout SP, Gupta VP, Krishna KL. Anti-oxidant and hepatoprotective activity of ethanolic and aqueous extracts of *Momordica dioica* Roxb. Leaves. J Ethnopharmacol. 2008; 115: 61-66.
- Janbaz KH, Nisar U, Ashraf M, Qadir MI. Spasmolytic, broncho -dilator and anti-oxidant activities of *Erythrina superosa* Roxb. Acta Pol Pharm. 2012; 69: 1111-17.
- Janbaz KH, Saeed SA, Gilani AH. Studies on the protective effects of caffeic acid and quercetin on chemical-induced hepatotoxicity in rodents. Phytomedicine 2004; 11: 424-30.
- Javed F, Qadir MI, Janbaz KH, Ali M. Novel drugs from marine microorganisms. Cr Rev Microbiol. 2011; 37: 245-49.
- Khalid SH, Qadir MI, Massud A, Ali M, Rasool MH. Effect of degree of cross-linking on swelling and drug release behaviour of poly (methyl methacrylate-co-itaconic acid) [P (MMA/IA)] hydrogels for site specific drug delivery. J Drug Deliv Sci Tech. 2009; 19: 413-18.
- Khan AZ, Mohammad A, Iqbal Z, Anis I, Shah MR, Nadeem S, Rabnawaz M, Shahidullah A, Khan H, Khan I. Molecular docking of viscosine as a new lipoxygenase inhibitor isolated from *Dodonaea viscose*. Bangladesh J Pharmacol. 2013; 8: 36-39.
- Khan YH, Mallhi TH, Sarriff A, Khan AH. Osteoporosis: Are healthcare professionals missing an opportunity. Springer Plus. 2013; 2: 1-5.
- Khan YH, Sarriff A, Khan AH. A review of knowledge, attitude and practices (Kap) of community population towards osteoporosis. J Appl Pharm. 2012; 4: 628.
- Kim DW, Kim KM, Choi JS, Lee SM. Isorhamnetin-3-O-galactoside protects against CCl₄-induced hepatic injury in mice. Biomol Ther. 2012; 20: 406-12.
- Kumar V, Chauhan S. Mulberry: Life enhancer. J Med Plant Res. 2008; 2: 271-78.
- Malik MNH, Alamgeer US, Qayyum A, Samreen S. Phytochemical analysis and cardiac depressant activity of aqueous methanolic extract of *Morus nigra* L. Fruit. J Appl Pharm Sci. 2012; 2: 39-41.
- Masood MI, Qadir MI, Shirazi JH, Khan IU. Beneficial effects of lactic acid bacteria on human beings. Cr Rev Microbiol. 2011; 37: 91-98.
- Mazimba O, Majinda RR, Motlhanka D. Anti-oxidant and antibacterial constituents from *Morus nigra*. Afr J Pharm Pharmacol. 2011; 5: 751-54.
- Naz S, Qadir MI, Ali M, Janbaz KH. Nanotechnology for imaging and drug delivery in cancer. J Chem Soc Pak. 2011; 34: 107-11.
- Oh H, Kim DH, Cho JH, Kim YC. Hepatoprotective and free radical scavenging activities of phenolic petrosins and flavo-

- noids isolated from *Equisetum arvense*. J Ethnopharmacol. 2004; 95: 421-24.
- Özgen M, Serçe S, Kaya C. Phytochemical and anti-oxidant properties of anthocyanin-rich *Morus nigra* and *Morus rubra* fruits. Sci Hortic. 2009; 119: 275-79.
- Padilha MM, Vilela FC, da Silva MJD, dos Santos MH, Alvesda-Silva G, Giusti-Paiva A. Antinociceptive effect of the extract of *Morus nigra* leaves in mice. J Med Food. 2009; 12: 1381-85.
- Padilha MM, Vilela FC, Rocha CQ, Dias MJ, Soncini R, dos Santos MH, da-Silva GA, Giusti-Paiva A. Anti-inflammatory properties of *Morus nigra* leaves. Phytother Res. 2010; 24: 1496-1500.
- Pawlowska AM, Oleszek W, Braca A. Quali-quantitative analyses of flavonoids of *Morus nigra* L. and *Morus alba* L. (Moraceae) fruits. J Agric Food Chem. 2008; 56: 3377-80.
- Qadir MI. Medicinal and cosmetological importance of *Aloe vera*. Int J Nat Ther. 2009; 2: 21-26.
- Qadir MI. Medicinal values of ginger. Int J Nat Ther. 2009; 3: 19-22.
- Qadir MI. Qadirvirtide. Pak J Pharm Sci. 2011; 24: 593-95.
- Sabir SM, Rocha JBT. Anti-oxidant and hepatoprotective activity of aqueous extract of *Solanum fastigiatum* (false "Jurubeba") against paracetamol-induced liver damage in mice. J Ethnopharmacol. 2008; 120: 226-32.
- Saboo SS, Tapadiya G, Farooqui IA, Khadabadi SS. Free radical scavenging, *in vivo* anti-oxidant and Hepatoprotective activity of folk medicine Trichodesma sedgwicki anum. Bangladesh J Pharmacol. 2013; 8: 58-64.
- Saddiqe Z, Naeem I, Maimoona A, Sautreau A, Hellio C. Assay of flavonoid aglycones with HPLC in four species of genus Hypericum. J Med Plants Res. 2011; 5: 1526-30.
- Sadeque MZ, Begum ZA. Protective effect of dried fruits of *Carica papaya* on hepatotoxicity in rat. Bangladesh J Pharmacol. 2010; 5: 48-50.
- Shanmugasundaram P, Venkataraman S. Hepatoprotective and anti-oxidant effects of *Hygrophila auriculata* (K. Schum) Heine Acanthaceae root extract. J Ethnopharmacol. 2006; 104: 124-28.
- Thakare SP, Jain HN, Patil SD, Upadhyay UM. Hepatoprotective effect of *Cocculus hirsutus* on bile duct ligationinduced liver fibrosis in Albino Wistar rats. Bangladesh J Pharmacol. 2009; 4: 126-30.
- Vimal V, Devaki T. Hepatoprotective effect of allicin on tissue defense system in galactosamine/endotoxin challenged rats. J Ethnopharmacol. 2004; 90: 151-54.
- Volpato GT, Calderon IMP, Sinzato S, Campos KE, Rudge MVC, Damasceno DC. Effect of *Morus nigra* aqueous extract treatment on the maternal-fetal outcome, oxidative stress status and lipid profile of streptozotocin-induced diabetic rats. J Ethnopharmacol. 2011; 138: 691-96.

Author Info

M. Imran Qadir (Principal contact) e-mail: mrimranqadir@hotmail.com